

CHILDHOOD CANCER AWARENESS CAMPAIGN

12 MAHINE 12 POSTER



Who is the Wolf in Sheep's Skin? **Leukemia Mimics**

Common Leukemia Symptoms one should Never Miss

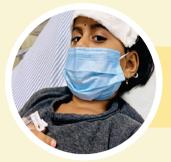

Prolonged Fever Consider Leukemia in Children with PUO

Lymphadenopathy Leukemia can Present with Painless Significant Lymphadenopathy

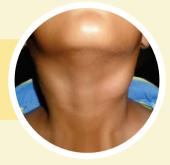

In India Leukemia affects about 20,000 children/year & accounts for 30% of childhood cancer It is most common between the age of 2-6 years

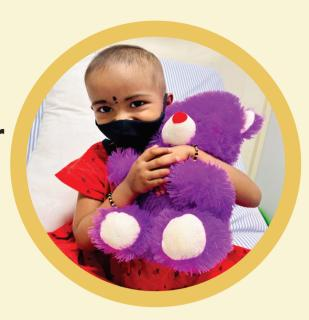

Bony Pain, Backpain, Arthritis Leukemia is a Differential for JIA

Pallor and Bleeding Manifestations Petechiae, Ecchymosis, Purpura

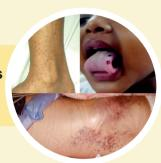

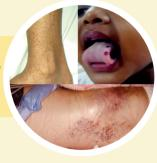

Gingival Hyperplasia Leukemic Infiltration of Gums Often Seen in AML

Chloroma/Proptosis Extramedullary Proliferation of Leukemic Blasts Often Seen in AML

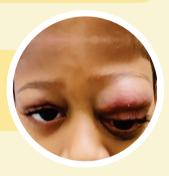

Asymmetrical Testicular Enlargement Leukemia Invading Testes, Present with a Painless Swelling

Facial Palsy Cranial Nerve Involvement - Lurking Shadow of CNS Leukemia

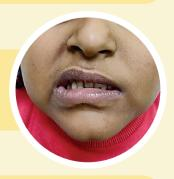

Leukemia Cutis Skin Involvement Especially in Congenital Leukemia

Mediastinal Mass Leukemia/Lymphoma may Present with Mediastinal Mass/Pleural Effusion

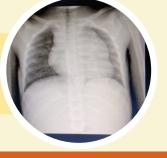

ALL IS THE MOST COMMON CHILDHOOD CANCER

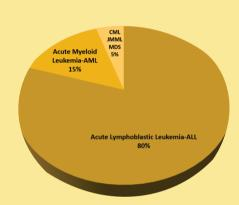

HOPE ON THE HORIZON: THE RISING **CURE RATES OF CHILDHOOD LEUKEMIA**

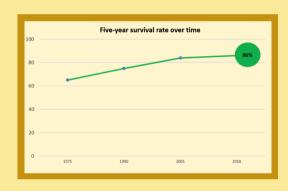



Spotting the signs early and prompt referral is the 1st key towards

Leukemia Cure



Dr G V Basavaraja National President 2024



President Elect 2025





Dr Vasant Khalatkar Dr Upendra Kinjawadekar Dr Yogesh Parikh





Dr Shripad Banavali Chairperson PHO Chapter of IAP



Dr Manas Kalra Hon Secretary PHO Chapter of IAP



Content Provider **Team Pediatric Hematology Oncology** St John's Medical College, Bengaluru



Project Coordinator Dr Archana M V Kasturba Medical College, Manipal